Double Marker

Patient Name: .., ANITA Race: INDIAN Physician:	Code: 222640047 DOB: 27/04/96 Reported: 21/09/22									
CLINICAL INFORMATION										
Estimation Method: from CRL of 67.8 mm on 20/09/22 Age at Term: 26.9 years EDD: 29/03/23 Gestation: Singleton IDDM: Unknown Smoker: Unknown Rh: Unknown IVF: Unknown Gestational Age: 13 weeks 0 day Specimen Code: 222640047 Specimen Date: 21/09/22 Received Date: 21/09/22 Weight: 63.8 kg Screening Status: Initial sample Para / Gravida: 0 / 1										
ULTRASOUND										
Sonographer: 000 Ultrasound Date: 20/09/22 <div style="border: 1px solid black; padding: 2px; display: inline-block;"> CRL: 67.8 mm NB: Present NT: 1.2 mm 0.92 MoM -0.11 Δ </div> 										
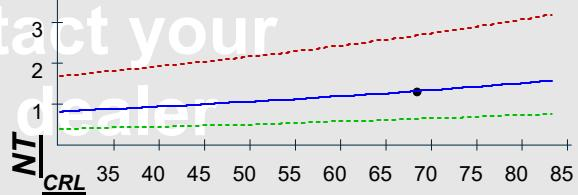

BIOCHEMISTRY										
<table border="1" style="width: 100%; border-collapse: collapse;"> <thead> <tr> <th style="width: 15%;">MARKER</th> <th style="width: 40%;">RESULT</th> <th style="width: 45%;">MoM</th> </tr> </thead> <tbody> <tr> <td>PAPP-A</td> <td>984.00 ng/ml</td> <td>0.68</td> </tr> <tr> <td>free β-hCG</td> <td>15.8 IU/L</td> <td>0.49</td> </tr> </tbody> </table>		MARKER	RESULT	MoM	PAPP-A	984.00 ng/ml	0.68	free β-hCG	15.8 IU/L	0.49
MARKER	RESULT	MoM								
PAPP-A	984.00 ng/ml	0.68								
free β-hCG	15.8 IU/L	0.49								
INTERPRETATION										
<u>Down Syndrome:</u> Screen Negative <u>Trisomy 18/13:</u> Screen Negative										
<div style="display: flex; justify-content: space-around; align-items: center;"> <div style="text-align: center;"> DS  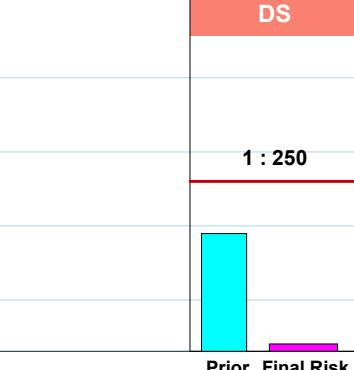 </div> <div style="text-align: center;"> T18/13   </div> </div>										